# Could the ENPP1 p.D85H Mutation be Associated with Hypophosphatemic Rickets?

Ender COŞKUNPINAR<sup>1</sup> 🕒, Sakin TEKİN<sup>2</sup> ២, Şükrü PALANDUZ<sup>1</sup> ២, Hakan AVCI<sup>3</sup> ២, Kıvanç CEFLE<sup>1</sup> ២, N. Ozan TİRYAKİOĞLU<sup>1</sup> ២, Ayşe KUBAT ÜZÜM<sup>2</sup> ២, Refik TANAKOL<sup>2</sup> ២, İlhan SATMAN<sup>2</sup> ២

<sup>1</sup>Department of Internal Medicine, Division of Medical Genetics, İstanbul University İstanbul School of Medicine, İstanbul, Turkey <sup>2</sup>Department of Internal Medicine, Division of Endocrinology and Metabolism, İstanbul University İstanbul School of Medicine, İstanbul, Turkev

<sup>3</sup>Department of Otolaryngology, İstanbul University İstanbul School of Medicine, İstanbul, Turkey

#### ABSTRACT

**Objective:** A 35-year-old Turkish male patient was referred to us with a year-long history of joint paint and congenital hearing loss. Family history revealed more family members with hearing loss without paraneoplastic syndrome. These findings led us to investigate the genetic alterations associated with familial hypophosphatemia, which revealed an ENPP1 mutation.

**Methods:** Serum samples were obtained after 12-hour fasting. The mutation analysis was performed using previously described primers. Total RNA was isolated from blood samples using Qiagen Total RNA extraction mini kit. cDNA samples were amplified using polymerase chain reaction (PCR), and these PCR products were purified using commercial kits. Following amplification and purification, the PCR products were sequenced.

**Results:** The patient was found to have hypophosphatemia, a high level of PTH, and elevated plasma alkaline phosphatase. Sequencing results revealed an ENPP1 p.D85H mutation.

**Conclusion:** We present the identification of an inactivating mutation in the ectonucleotide pyrophosphatase/phosphodiesterase-1. The substituted amino acid residue is highly conserved in ENPP1. At present, we have no further explanation, but our results suggest that ENPP1 p.D85H mutation may be associated with hypophosphatemic rickets accompanied by hearing loss.

Keywords: Hypophosphatemic rickets, hearing loss, ENPP1, mutation

# Introduction

Serum phosphate levels of less than 2.5 mg/dL are defined as hypophosphatemia. Phosphate is a crucial component of bone structure. It facilitates adenosine triphosphate (ATP) transport during cell cycle, and its levels in serum affect the enzyme activity (1). Increased phosphate levels are regulated by decreased Vitamin D and increased parathyroid hormone levels. Phosphate regulation is facilitated by parathyroid hormone (PTH) via distal tubules; however, the mechanism remains unknown (2). Recent studies revealed that the gene responsible for the regulation of phosphate levels is located on the X chromosome, and mutations in this gene result in hypophosphatemic rickets (3). Hypophosphatemia is not associated with race or gender in Caucasians except X-linked hypophosphatemic rickets. Acquired hypophosphatemia is most commonly seen during the transition from puberty to adulthood. With increasing age, it accompanies alcoholism, cancers, malabsorption, and vitamin D deficiency (4). While patients with hypophosphatemia are usually asymptomatic, X-linked hypophosphatemic rickets is characterized by a short stature, bone pain, and radiological findings (5). In addition, the patients have low 1.25 dihyrodxyvitamin D3 levels. If hy-

Cite this article as: Coşkunpınar E, Tekin S, Palanduz Ş, Avcı H, Cefle K, Tiryakioğlu NO, et al. Could the ENPP1 p.D85H Mutation be Associated with Hypophosphatemic Rickets? Bezmialem Science 2018; 6: 126-9

Address for Correspondence: Ender COŞKUNPINAR, Department of Internal Medicine, Division of Medical Genetics, Istanbul University Istanbul School of Medicine, Istanbul, Turkey E-mail: ecoskunpinar@gmail.com ©Copyright 2018 by Bezmialem Vakif University - Available online at www.bezmialemscience.org Received: 30.03.2017 Accepted: 17.04.2017 pophosphatemia and low 1.25 dihyrodxyvitamine D3 levels are accompanied by high PTH levels, secondary hyperparathyroidism and intestinal malabsorption is suspected (6). Our case had all the mentioned symptoms, in addition to hearing loss. The accompanying hearing loss led us to the genetic investigation as previously described. An early onset conductive hearing loss may further distinguish the ENPP1-related hypophosphatemia from other types of hypophosphatemia (7). A 35-year-old Turkish male patient was referred to us with a year-long history of joint pain and congenital hearing loss. Magnetic resonance imagining (MRI) results were compatible with osteomalacia. Family history revealed other family members with hearing loss. Further investigations showed no signs of paraneoplastic syndrome. The TmP-GFR was also compatible with a phosphate loss in urine. These findings led us to investigate the genetic alterations associated with familial hypophosphatemia, which in turn revealed a ENPP1 mutation.

# Methods

Written informed consent was obtained from all patients, and the study was approved by the Ethical Committee of the Istanbul School of Medicine (2014/792-247). All measurements were performed on the serum samples obtained after 12-hour fasting, isolated by centrifugation within 30 min following blood drawing, and stored at  $-80^{\circ}$ C before the biochemical analysis. A mutation analysis was performed using the previously described primers, covering a 569 bp region on ENPP1 cDNA, corresponding to the region between amino acid residues 745 and 941. The total RNA was isolated from blood samples using Qia-

Table 1. Biochemica	l data of the patients
---------------------	------------------------

Parameter	Results	Reference Range
Creatinine	0.6 mg/dL	0.7 -14 mg/dL
Albumin	4.95 g/dL	3.2 - 5.5 g/dL
Sodium	135 mmol/dL	135 - 146 mmol/dL
Potassium	4.9 mmol/dL	3.5 - 5.1 mmol/dL
Chloride	98 mmol/dL	95 - 107 mmol/dL
Phosphorus	1.9 mg/dL	2.7 - 4.5 mg/dL
Calcium	9.1 mg/dL	8.5 - 10.5 mg/dL
25OHD	38 (ng/ml)	20 - 40 (ng/ml)
Alkaline Phosphatase	246 IUL	44 - 147 IU/L
TMP	80%	95% - 100%
TMP-GFR	0.62 mmol/L	0.96 - 1.44 mmol/dL

TMP: Tubular Reabsorption of Phosphate; TMP-GFR: Tubular Reabsorption of Phosphate - Glomerular Filtration Rate

gen Total RNA extraction mini kit. The isolated RNA samples were converted to cDNA by commercial kits. The cDNA samples were amplified using the PCR, and these PCR products were purified. Following amplification and purification, the PCR products were sequenced.

#### Statistical analyses

The detected mutation was compared to the known sequences in various databases. None of the compared sequences included the p.D85H mutation. Since the study involves mutation detection by sequencing, a database comparison statistical analysis was not required.

# Results

All ions and hormones were measured in the serum. The patient was found to have hypophosphatemia, a high level of PTH, an elevated plasma alkaline phosphatase level, normal levels of serum calcium, and vitamin D metabolites (25OH and 1.25 (OH)2), consistent with hypophosphatemic rickets (Table 1). Sequencing results revealed a novel mutation (NM\_006208.2: c.G1444C, NP\_006199.2: p.D85H). The patient was heterozygous for this mutation, while his parents and sibling did not harbor the mutation (Figure 1).

#### Discussion

The ENPP1 gene resides in a chromosomal locus that is a suggestive quantitative trait locus for the bone loss in rats (8). We present the identification of an inactivating mutation in the ectonucleotide pyrophosphatase/phosphodiesterase 1 (ENPP1) gene causing autosomal recessive hypophosphatemic rickets (ARHR). Thus, we hypothesized that the ENPP1 activity may play a role in this trait, which will affect the bone loss

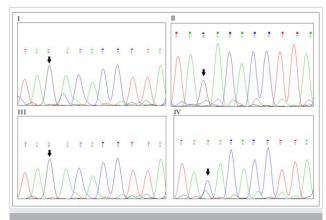

Figure 1. The father (I), mother (II), and brother (III) are homozygous (G/G) wildtype, whereas the patient (IV) harbors a heterozygous (G/C) c.1444G>C (Asp852His) mutation. Arrows indicate the position of the mutation

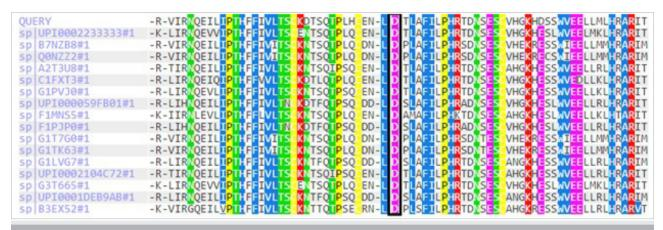

Figure 2 . The ENPP1 protein sequence alignment across different species. The black box indicates the conserved aspartic acid residue

in turn, as observed in the hypophosphatemic patients. Because the proband is from Turkey, we decided to investigate the previously reported mutations in Turkish patients. The substituted amino acid residue is highly conserved in ENPP1 (Figure 2). Since the 3D structure of the ectonucleotide pyrophosphatase is yet to be revealed, the mutation was not modeled. Instead, we used the online mutation effect prediction software, which predicted a highly damaging mutation. The polyphen-2 scoring of mutation effect indicated a highly damaging mutation, where a score closer to 1 indicates a more damaging effect (score: 0.961, sensitivity: 0.78, specificity: 0.95) (9). The Sorting Intolerant from Tolerant (SIFT) scoring of mutation effect also indicated a damaging mutation (SIFT score: 0; a score closer to 0 indicates a more damaging effect) (10). At present, we have no further explanation, but our results suggest that the ENPP1 p.D85H mutation may be associated with hypophosphatemic rickets accompanied by hearing loss.

### Conclusion

Our results suggest that the ENPP1 p.D85H mutation may be associated with hypophosphatemic rickets accompanied by hearing loss.

**Ethics Committee Approval:** Ethics committee approval was received for this study from the ethics committee of the İstanbul University İstanbul School of Medicine (2014/792-247).

**Informed Consent:** Written informed consent was obtained from volunteers who participated in this study.

Peer-review: Externally peer-reviewed.

Author Contributions: Concept – E.C., S.T., Ş.P.; Design – E.C., K.C., N.O.T.; Supervision – İ.S., Ş.P., Ş.Ö.; Resources – Ş.P., E.C.;

Materials – E.C., H.A., S.T., A.K.Ü., R.T.; Data Collection and/ or Processing – E.C., N.O.T., K.C.; Analysis and/or Interpretation – Ş.P., E.C., İ.S., A.K.Ü., R.T.; Literature Search – N.O.T., H.A.; Writing Manuscript – E.C.; Critical Review – E.C., H.A., S.T., Ş.Ö., K.C., A.K.Ü., R.T.

**Conflict of Interest:** The authors have no conflict of interest to declare.

Financial Disclosure: The authors declared that this study has received no financial support.

#### References

- 1. Hruska KA. and Lederer, ED. Hyperphosphatemia and hypophosphatemia. Primer on the metabolic bone diseases and disorders of mineral metabolism. 6th. 2006
- Ambuhl PM, Meier D, Wolf B, Dydak U, Boesiger P, Binswanger U. Metabolic aspects of phosphate replacement therapy for hypophosphatemia after renal transplantation: impact on muscular phosphate content, mineral metabolism, and acid/base homeostasis. Am J Kidney Dis 1999; 34: 875-83. [CrossRef]
- Drezner MK. PHEX gene and hypophosphatemia. Kidney Int 2000; 57: 9-18. [CrossRef]
- Kagansky N, Levy S, Koren-Morag N. Hypophosphataemia in old patients is associated with the refeeding syndrome and reduced survival. J Intern Med 2005; 257: 461-8. [CrossRef]
- Santos F, Fuente R, Mejia N, Mantecon L, Gil-Peña H, Ordoñez FA. Hypophosphatemia and growth. Pediatr Nephrol 2013; 28: 595-603. [CrossRef]
- Hicks W, Hardy G. Phosphate supplementation for hypophosphataemia and parenteral nutrition. Curr Opin Clin Nutr Metab Care 2001; 4: 227-33. [CrossRef]
- Steichen-Gersdorf E, Lorenz-Depiereux B, Strom TM, Shaw NJ. Early onset hearing loss in autosomal recessive hypophosphatemic rickets caused by loss of function mutation in ENPP1. J Pediatr Endocrinol Metab 2015; 28: 967-70. [CrossRef]
- 8. Levy-Litan V, Hershkovitz E, Avizov L, Leventhal N, Bercovich D, Chalifa-Caspi V, et al. Autosomal-recessive hy-

pophosphatemic rickets is associated with an inactivation mutation in the ENPP1 gene. Am J Hum Genet 2010; 86: 273-8. [CrossRef]

9. Adzhubei IA, Schmidt S, Peshkin L, Ramensky VE, Gerasimova A, Bork P, et al. A method and server for predicting damaging missense mutations. Nat Methods 2010; 7: 248-9. [CrossRef]

 Kumar P, Henikoff S, Ng PC. Predicting the effects of coding non-synonymous variants on protein function using the SIFT algorithm. Nat Protoc 2009; 4: 1073-81.[CrossRef]